

# Radan DŽODIĆ Ivan MARKOVIĆ

INSTITUTE FOR ONCOLOGY AND RADIOLOGY OF SERBIA, BELGRADE, SERBIA AND MONTENEGRO

# Surgery for minimal breast cancer

KEYWORDS: Breast Neoplasms; Diagnosis; Surgery; Surgical Procedures, Operative

#### INTRODUCTION

Breast is the symbol of sexuality and motherhood. Unfortunately, it is the target of the most frequent malignant tumor in women. Breast cancer surgeon has the key role in prevention, early detection, treatment, and quality of life for patients with breast cancer.

One million women get breast cancer every year. The incidence in the USA is 100/100.000 and in Europe 46-73/100.000. The higher incidence is registered in developed countries. There are 3.500 to 4.000 new cases of breast cancer in Serbia every year. In central Serbia, there was 2759 new cases and 1015 deaths of breast cancer registered in year 2002 (1). The similar incidence is registered in Balkan countries.

Thirty percent of women in developed countries have cancer *in situ* and another 30% have tumor less than 2 cm in diameter at the time of diagnosis. Furthermore, almost 80% does not have lymph node metastases. The situation in developing countries is much worse. Only 1% of cancer *in situ* and about 10% of tumors less than 2 cm in diameter at the time of diagnosis. About 80% does not have lymph node metastases.

The answer to this problem should be search in insufficient screening programs, and education of doctors and population itself.

#### DIAGNOSTIC SURGERY FOR BREAST CANCER

#### **Indications**

In era of mass breast cancer screening, diagnostic surgery and breast cancer surgeon are the key stone in obtaining specimens for histopathology examination of non-palpable but mammography visible breast lesions, as well as palpable suspicious lesions not seen on mammography or ultrasonography (2). Diagnostic surgery has two goals:

- To remove suspicious lesions
- To preserve breast symmetry

## **Explorative surgery for non-palpable lesions**

Microcalcifications have become a synonym for non-palpable breast lesions. But, not all microcalcifications are suspicious as malignant. Mrs. Le Gal from Curie Institute has defined five types of microcalcifications and ranges them

Address correspondence to:

Prof. Dr. Radan Džodić, Institute for Oncology and Radiology of Serbia, Pasterova 14, 11000 Belgrade, Serbia and Montenegro

The manuscript was received: 30.09.2005.

Accepted for publication: 15.10.2005.

according to risk of breast cancer (3) (Table 1).

Table 1. Types of microcalcifications

Type of microcalcifications	Incidence of cancer		
Type 1: sediment like	0%		
Type 2: round and regular	22%		
Type 3: dusty	36%		
Type 4: polymorph	56%		
Type 5: vermicular	91%		

The operation is most commonly performed in cases of suspected, proliferative dysplasia (plaque), Paget's disease, or nipple secretion.

Considering non-palpable lesions a preoperative locating is performed. It usually done on computed stereotaxic mammographs using a special wire to hook the lesion. Immediately the patient is sent to operating theatre were surgeon removes a small portion of breast tissue around the hook and send it to specimen mammography in order to confirm that he has removed microcalcifications described on mammography. In cases of residual lesion in the breast, the excision is repeated (Figure 1A,B).

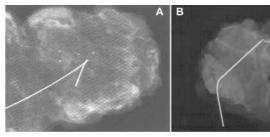

Figure 1 A,B. Specimen mammography for microcalcifications

After the confirmation by radiologist, the specimen is frozen-section examined. There is an approximately 30% of false negative findings on frozen-section so some authors suggest to wait for definitive histopathology. Definitive surgery is planed according to pathology report and patients decision. Breast conserving surgery and sentinel node biopsy is usually performed. In some cases mastectomy with or without primary reconstruction is indicated.

ROLL (radio-guided occult lesion locating) technique enable detection of non-palpable lesions by intraoperative detecting of radio colloid ("hot spot") applied preoperatively by ultrasound guided injection. The technique is based on same principles of sentinel lymph node mapping. In cases of diffuse micro-calcifications, locating is not necessary. Skin incision is placed inframammary, whole breast is explored from pectoral plane, and tissue samples are taken and sent to histopathology examination.

*In situ* cancer is potentially curable at the time of diagnosis. Mastectomy could cure almost all of patients, but for majority of them could be an "over-treatment" Still, inadequate treatment caries a risk of invasive breast cancer.

Lobular cancer *in situ* (LCIS) could be cured with surgery alone, but the extent of operation goes from biopsy to bilateral mastectomies, considering the multifocal appearance. Actually, there is no consensus about the best approach for *in situ* cancer.

Ductal cancer *in situ* (DCIS) precedes invasive cancer. Therapeutic dilemmas:

- Mastectomy provides curability in 100% of cases "over-treatment"?
- Incidence of local relapse is 5-60% which one is more probable?
- Risk depends on size of DCIS, extent of surgery, free margins, histology subtype,
- Breast conserving surgery (BCS) followed with postoperative radiotherapy should provide the same outcome as mastectomy.

Algorithm of management of ductal carcinoma *in situ* is schematically shown (Figure 2).

## **Global breast exploration**

The surgical exploration in cases of proliferative dysplastic zones in the breast is sometimes suggested to the patient with positive family history for breast



cancer or positive BRCA genes, fear of malignant tumor, atypical cytology findings or multiple fibroadenomas. In such cases on patients decision global breast exploration and biopsies of suspecting zones is performed via inframammary incision (Figure 3).

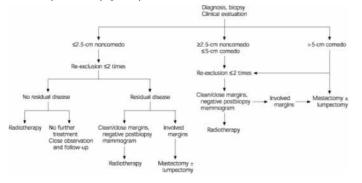

**Figure 2.** Management of ductal carcinoma *in situ* (Reprinetd from Levitt SH. Radiotherapy for breast cancer. In: Kavanagh JJ, Singletary SE, Einhorn N, DePetrillo AD, eds. Breast cancer. Malden, Mass.: Blackwell Science; 1999. p. 106.)

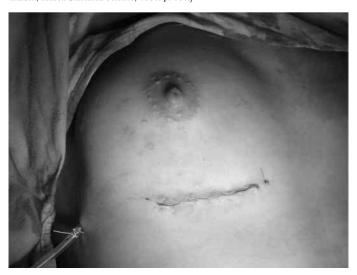

Figure 3. Inframmamary incision

### **Excision biopsy for nipple secretion**

The operation is indicated in cases of nipple secretion with atypical cytology findings, ductectasia, intraductal papilloma with blood secretion. The approach is periareolar and dissection of critical duct is performed towards pectoral fascia. The specimen is routinely examined on frozen-section (4) (Figures 4 A,B).

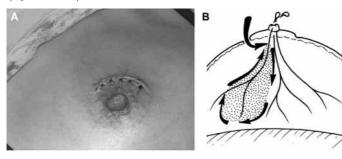

Figure 4 A,B. Paraareolar incision

#### Palpable tumor

Diagnostic surgery of palpable tumor comprises lumpectomy for frozen-section examination to obtain data of cancer size, type, extension, and free margins. Surgeon - pathologist intraoperative consultation are crucial in decision of type of operation. Type of lumpectomy is dictated by tumor location.

#### **Excision biopsy of suspecting breast tumor**

Skin incision is usually placed above the tumor, but it could be done as paraareolar or inframammary incision. It there is a skin impression excision is recommended. The glandular tissue should be cut vertically towards deep breast fascia with the minimal free margins of 1 centimeter. The tissue specimen is oriented and sends to frozen-section examination. Tumor size and free margins are analyzed by pathologist. In cases of close margins re-excision should be done.

#### New technologies

Mammotom - is a new computerized machine, which enables sampling of non-palpable breast lesions guided by ultrasonography under local anesthesia. Mammary ductoscopy is new endoscopic method, which enables visualization of intraductal pre-malignant and malignant tumors using fiber-optic equipment (5).

## Breast conserving surgery (BCS) for early breast cancer

Mastectomy is no longer a synonym for breast cancer surgery. Early diagnosis and advantages of neo-adjuvant chemotherapy and postoperative radiotherapy enabled breast-conserving surgery for breast cancer less than 25 mm in diameter (6,7).

#### Types of operation

- Lumpectomy/qudrantectomy with axillary node dissection (level I and II)
- Lumpectomy/qudrantectomy with sentinel lymph node biopsy SLNB (dissection if positive)
- Lumpectomy with SLNB and intraoperative radiotherapy (ELIOT) (8).

After partial breast removal a good esthetic results could be achieved with intra-glandular flaps so a plastic surgeon is an important member of multidisciplinary team (9) (Figure 5 A,B,C).

Sentinel lymph node biopsy has become a routine procedure in specialized centers (10). In cases of negative SLN, axillary dissection could be avoided as well the consequent morbidity. Off course, if the SLN caries metastases immediate dissection is indicated.

The results of some randomized follow-up studies of relapse rate and survival of patients without axillary dissection if SLN were negative, are expecting this year (Table 2).

**Table 2.** On-going randomized studies of patients without axillary disection if SCN were negative

Trial	Begin	Inclusions	No pts	Method	
Milan	1998	2 years	516	Isotopic	
NSABP B32	1999	4 years	4000	Blue and isotope	
ACOSOG Z0010 1999		3 years	5300	Blue and isotope	
ALMANAC	1999	2 years	1260	Blue and isotope	

#### **Indications for BCS:**

- Solitare tumor (T1, possibly to 3 cm in diameter in big breast)
- Independent to cancer type or location in the breast
- Clinically N0 or N1
- Patients decision

## **Contraindications for BCS:**

#### Absolute

- Two or more tumors
- Synchronous suspecting microcalcifications
- Preoperative radiotherapy
- Pregnancy
- Impossible to obtain "free" margins

## Relative

- Collagenosis
- Vascular diseases
- Tumor size



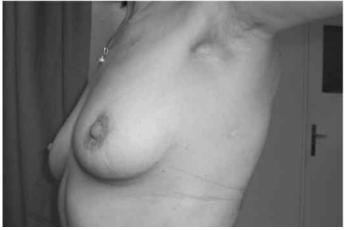

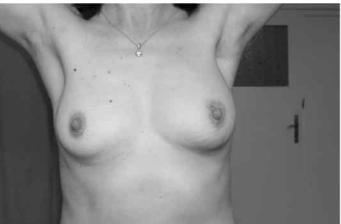

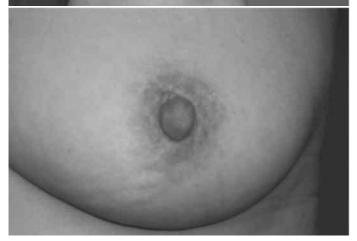

Figure 5 A,B,C. Good cosmetic and functional results of BCS via inframammary and axillary incision

In cases when BCS is contraindicated mastectomy with immediate breast reconstruction should be considered.

## BCS - psychological aspects and outcome

Patients wish is always crucial in decision of operation type. Women with preserved breast have significantly less depression, anxiety, insomnia, and fear of relapse and death (11,12).

Randomized studies have shown a higher incidence of local relapse in patients not receiving a postoperative radiotherapy after BCS (13).

Many prospective randomized clinical trials have shown no difference in survival of patients treated with BCS plus radiotherapy in comparison to those treated with mastectomy for early breast cancer (Table 3).

**Table 3.** Prospective randomized studies of outcome of BCS plus RT vs mastectomy

Trial	Endpoint (years)	BCS & RT	Mastectomy	(P value)
Milan Cancer Institute Trial (n = 701)	18	65	65	(NS)
Institut Gustave-Roussy (n = 179)	15	73	65	(0.19)
NSABP B-06 (n = 1,843)	12	63	59	(0.12)
National Cancer Institute (n = 237)	10	77	75	(0.89)
EORTC (n = 903)	8	54	61	(NS)
Danish Breast Cancer Group (n = 905)	6	79	82	(NS)

Adapted from Winchester DP, Cox JD. Standards for diagnosis and management of invasive breast carcinoma. CA Cancer J Clin 1998;48:85.

#### **REFERENCES**

- 1. Institut za zaštitu zdravlja Srbije "Dr Milan Jovanović Batut". Incidenca i mortalitet od raka u Centralnoj Srbiji 2002. Registar za rak u Centralnoj Srbiji, Izveštaj br. 2. Beograd; 2004.
- Consensus Meeting, In "Fibrocystic disease" of the fibre breast precancerous? Arch Pathol Lab Med 1986:110:171.
- 3. Le Gal M, Chavanne M, Pellier D. Valeurs diagnostique des microcalcifications groupées découvertes par mammographie. A propos de 227 cas avec revérification histologique et sans turneur palpable. Bull Cancer 1984;71:57-64.
- 4. Petit JY. Cancer du sein Chirurgie diagnostique, curative et reconstructrice MEDSI/Mc Graw-Hill; 1991.
- 5. Mokbel K, Escobar P.F, Matsunaga T. Mammary ductoscopy: current status and future prospects. EJSO 2005;31(1):3-8.
- **6.** Veronesi U, Cascinelli N, Mariani L, Greco M, Saccozzi R, Luini A, et al. Twenty-year-follow-up of randomized study comparing breast-conserving surgery with radical mastectomy for early breast cancer. N Engl J Med 2002;347(16):1227-32.
- 7. Prekajski M, Džodić R, Borojević N, et al. Breast preservation surgery as a primary treatment for breast carcinoma. J BUON 2 1977:131-5.
- 8. Veronesi U, Gatti G, Luini A, Intra M, Giocca M, Sanhez D, et al. Full-dose intraoperative radiotherapy with electrons during breast-conserving surgery. Arch Surg 2003;138(11):1253-6.
- **9.** Petit JY, Rietjens M. Deformity following tumorectomy and partial mastectomy. In: Noone B, editor. Plastic and reconstructive surgery of the breast. Philadelphia: B.C. Decer Inc; 1991.
- **10.** Giuliano AE, Jones RC, Brennan M, et al. Sentinel lymphadenectomy in breast cancer. J Clin Oncol 1997; 15:2345-50.
- 11. McArdle JM. Reduced psychological morbidity after breast conservation. Br J Surg 1990;77:1221-3.
- **12.** Curran D. Quality of life of early-stage breast cancer patients treated with radical mastectomy or breast-conserving procedures: results of EORTC Trial 10801. Eur J Cancer 1998;34:307-14.
- **13.** Fisher B, et al. Reanalysis and results after 12 years of follow-up in a randomized clinical trial comparing total mastectomy with lumpectomy with or without irradiation in the treatment of breast cancer. N Engl J Med 1995;333:1456-61.