

Vesna BOŽIĆ-MIHAJLOVIĆ<sup>1</sup> Miroslav OPRIĆ<sup>2</sup> Predrag PETROVIĆ<sup>3</sup> Petar SPASIĆ<sup>4</sup> Klaus KAYSER<sup>5</sup>

DEPARTMENT OF PATHOLOGY, INSTITUTE OF CARDIO-VASCULAR DISEASE, CLINICAL CENTER OF SERBIA, BELGRADE, YUGOSLAVIA

DEPARTMENT OF PATHOLOGY, CLINICAL CENTER

BEŽANIJSKA KOSA", BELGRADE, YUGOSLAVIA

INSTITUTE OF CARDIOVASCULAR DISEASE, CLINICAL
CENTER OF SERBIA, BELGRADE, YUGOSLAVIA

ACADEMY OF MEDICAL SCIENCE, SERBIAN MEDICAL
SOCIETY, BELGRADE, YUGOSLAVIA

DEPARTMENT OF PATHOLOGY, THORAXKLINIK,
HEIDELBERG, GERMANY

# First experience in international teleconsultation in cardiovascular pathology

Remote consultation via e-mail can be used for so-called store-and-forward telemedicine. The pathologist is in a position to make maximum use of the potential of Internet for transmitting both texts and images from one end of the globe to the other. The authors present their experiences in international telepathology consulting services in the field of cardiovascular pathology by the e-mail, the first one in Clinical Center of Serbia. The captured image files were attached to e-mail messages, which contained patients' information and sent through the Internet to the Department of Pathology, Thoraxklinik, Heidelberg, Germany, for telepathology consultation and interpretation. The authors present positive results of the first international telepathology consultation by ordinary e-mail between Serbia and Germany.

**KEY WORDS:** Telepathology; Remote Consultation; Referral and Consultation; Leiomyoma; Aortic Diseases

Archive of Oncology 2001,9(2):119-121@2001,Institute of Oncology Sremska Kamenica, Yugoslavia

# INTRODUCTION

elepathology uses telecommunication technologies to transfer images, clinical and anamnestic data, to specialized centers particularly for teleconsultation and continuous education. Remote consultation via e-mail can be used for so-called store-and-forward telemedicine. The pathologist is in a position to make maximum use of the potential of Internet for transmitting both texts and images from one end of the globe to the other. The authors present their experiences in international telepathology consulting services in the field of cardiovascular pathology by the e-mail, the first one in Clinical Center of Serbia.

## CASE REPORT

# Case 1.

A 46-years old man with clinical diagnosis: "Aneurysm of the ascending aorta" (Ascending aortic aneurysm). Surgical specimen is a part of the wall of the ascending aorta. Serial sections of the aortal tissue were stained: Figure 1. H&E, 16x10; Figure 2. Masson trichrome, 25x10; and Figure 3. elastin Van Gieson, 25x10. Histological diagnosis: Aortal cystic medial necrosis.

Address correspondence to:

Dr Vesna Božić-Mihajlović, Department of Pathology, Institute of Cardiovascular Disease, Clinical Center of Serbia. Koste Todorovića 8, 11000 Belgrade

The manuscript was received: 13. 04. 2000.

Provisionally accepted: 15. 04. 2001.

Accepted for publication: 20.04. 2001.

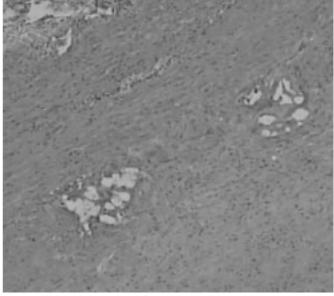

Figure 1. Aortal cystic medial necrosis, H&E, 16x10

Histological appearance:

There is a considerable fragmentation and disruption of elastic fibers in the media of the aorta, particularly in areas of mucoid degeneration. A large basophilic pool of mucoid material disrupts the medial layer.

#### Case 2.

A 36 years old woman. Clinical diagnosis: "Metastasis of abdominal tumor into the heart". Plugs of the tumour extend as far as inferior vein cava and even grows into the right atrium.

The first episode was seven years ago presented with large

intraabdominal tumor and ascites. Following were abdominal salpingoectomy. The previous histological diagnosis was not documented because the patient is a refugee, but during seven years after the surgery the patient was well. Recently, she was admitted at the Institute of cardiovascular disease Clinical Center of Serbia with moderate tricuspid failure.

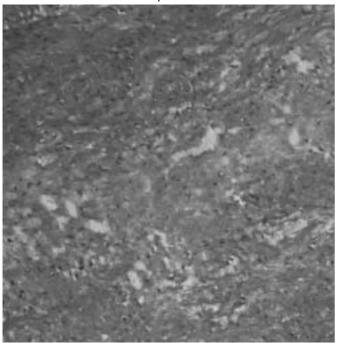

Figure 2. Aortal cystic medial necrosis, masson trichrome, 25x10

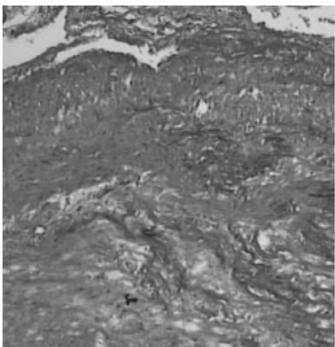

Figure 3. Aortal cystic medial necrosis, elastin van Gieson, 25x10

Tissue of the tumor found at this time in the right atrium (248 gr. 20x5x5 cm) was prepared for pathohistology and immunohistochemistry markers for light microscopy analysis: Figure 4. H&E, 16x10; Figure 5. Myoglobin +, 25x10; Figure 6. Desmin+,

25x10; S-100 +/-. Histological diagnosis: Benign metastasizing leiomyoma. (Leiomyomatosis peritonealis disseminata)

Histological examination revealed that the tumor was composed of interlaced bundles of smooth muscle tissue intermixed with fibrous tissue and with a variety of degenerative changes, hyaline changes, and calcification, myxoid degeneration and patchy necrosis.

Immunostains for myoglobin and desmin were positive, but for S-100 was slightly positive.



Figure 4. Benign metastasizing leiomyoma, H&E, 16x10

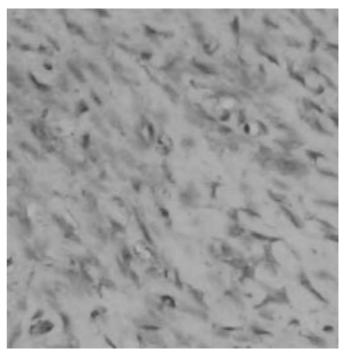

Figure 5. Benign metastasizing leiomyoma, myoglobin +, 25x10



Figure 6. Benign metastasizing leiomyoma, desmin +, 25x10

# MATERIALS AND METHODS \_\_\_\_

The selected histological images of two cases (H&E, elastin Van Gieson, Masson trichrome and immunostains) at various levels of resolution were prepared in the Department of Pathology of the Institute of cardiovascular diseases of Clinical Center of Serbia. The colored images were prepared in the Department of Pathology of Clinical Center "Bežanijska Kosa" by CCD color video camera installed on a LEICA Q500win system for image analysis. The captured image files were converted into compressed JPEG format and ten (4+6) images attached to e-mail messages, which contained patients' information and sent through the Internet to the Department of Pathology, Thoraxklinik, Heidelberg, Germany, for telepathology consultation and interpretation.

### RESULTS

In our cases telepathology consultation by ordinary e-mail was useful and successful. No additional images were requested. There was diagnostic concordance between original and telepathological main diagnosis.

### CONCLUSION

Our first results recognize the usefulness of international telepathology consultation by e-mail.HIV infection.

## **Acknowledgments**

We are grateful to Mr. Mirko Rončević, President of DieMMe Company, for his excellent technical help.

## REFERENCES \_\_\_\_\_

- Beltrami CA, Della Mea V. Second opinion consultation through the Internet. A three years experience. Adv Clin Path 1998;2:146-8.
- 2. Della Mea V. Internet electronic mail: a tool for low-cost telemedicine. J Telemed Telecare 1999;5:84-9.
- Kayser K, Kayser G. Basic aspects of and recent developments in telepathology in Europe, with specific emphasis on quality assurance. Anal Quant Cytol Histol 1999;21: 319-28.
- Kayser K, Szymas J, Weinstein R. Telepathology. Berlin Heidelberg: Springer-Verlag; 1999.
- 5. de Sa M, Moshkovitz Y, Butany J, David TE. Histologic abnormalities of the ascending aorta and pulmonary trunk in patients with bicuspid aortic valve disease: clinical relevance to the ross procedure. J Thorac Cardiovasc Surg 1999:118:588-94.
- Tribondeau P, Avril A, Guyon F, Bussieres E, Stockle E, Becat A. Intravenous leiomyomaosis of uterine origin with cardiac extension. A case report and review of the literature. J Gynecol Obstet Biol Reprod (Paris) 1997;26:187-92.
- Katsumata T, Shinfeld A, Houel R, Westaby S. Pelvic leiomyoma in the right atrium. Ann Thorac Surg 1998;66:2095-6.
- Kullo IJ, Oh JK, Keeney GL, Khandheria BK, Seward JB. Intracardiac leiomyomatosis: echocardiographic features. Chest 1999:115:587-91.
- Koh DM, Burn PR, King DM. Benign metastasizing leiomyoma with intracaval leiomyomatosis. Br J Radiol 2000;73:435-7.
- 10. Wakiyama H, Sugimoto T, Ataka K, Yamashita C, Tsuji Y, Nakagiri K et al. Intravenous leiomyomatosis extending into the right ventricular cavity: one-stage radical operation using cardiopulmonary bypass-a case report. Angiology 2000;51:505-9.